2/6  
FIG. 2

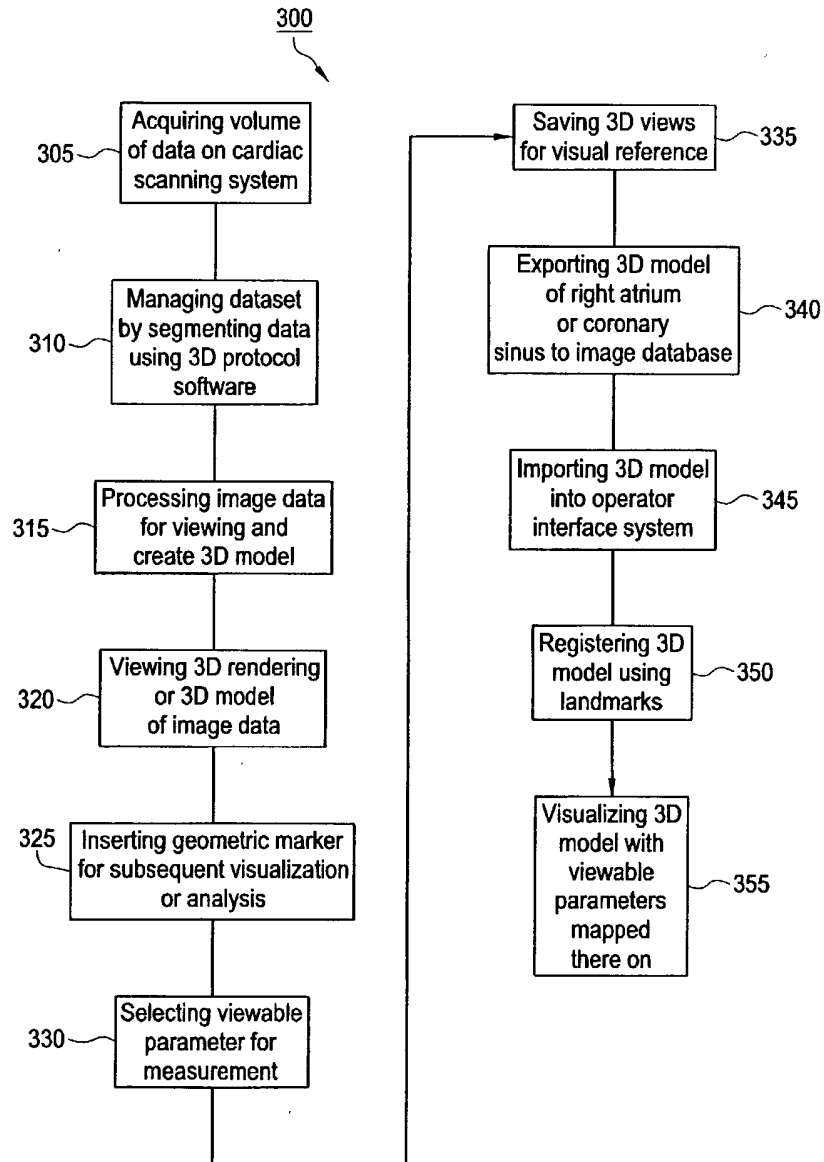

3/6



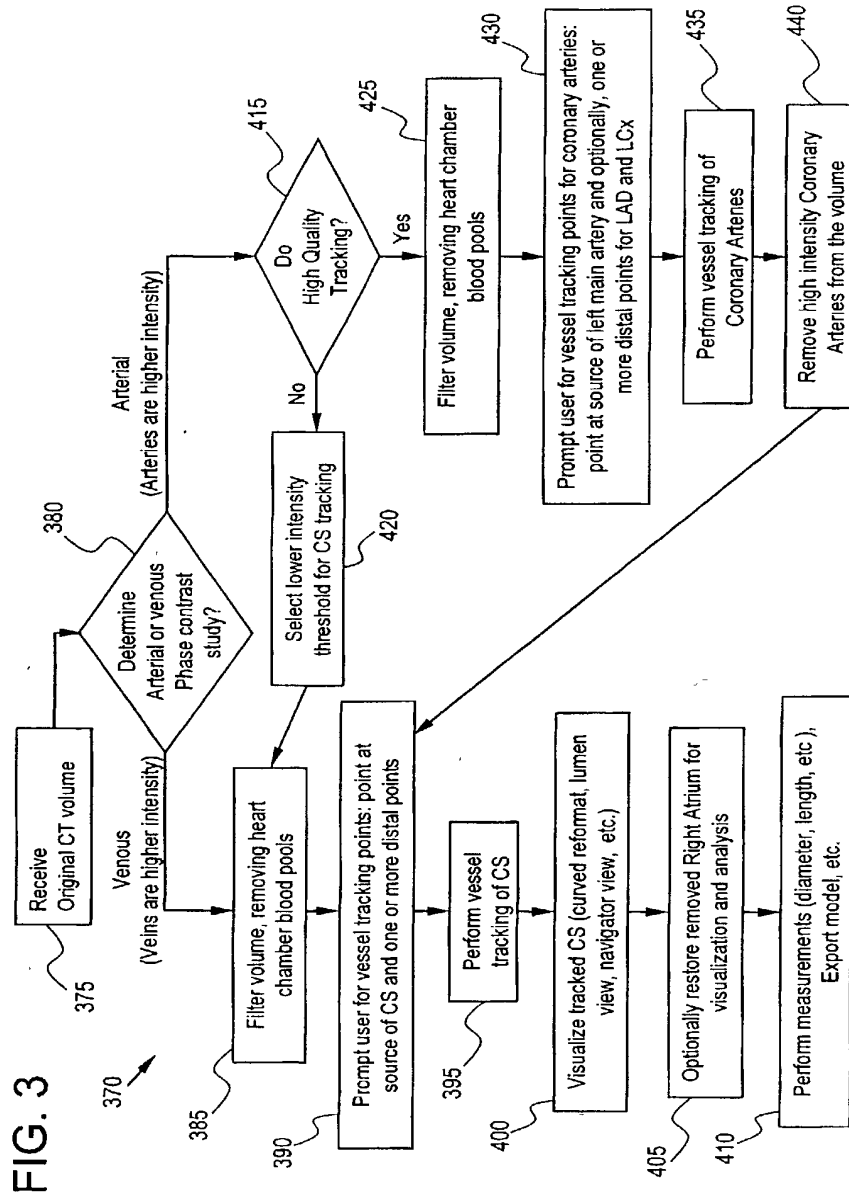

4/6

FIG. 4



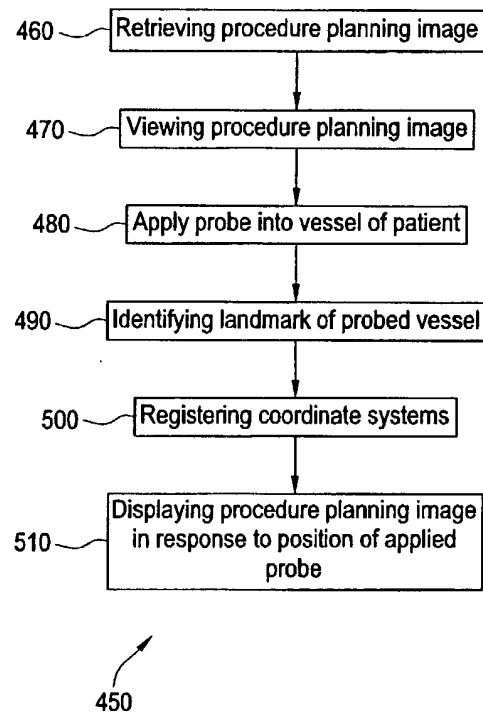

Navigator View of CS Origin from within the Right Atrium

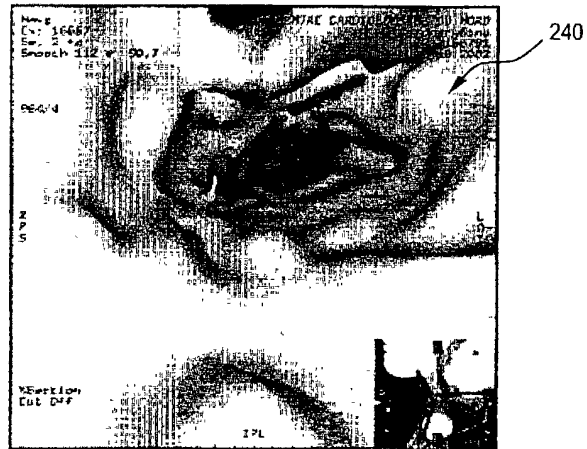

FIG. 6

Navigator view within CS near intersection of CS and circumflex

